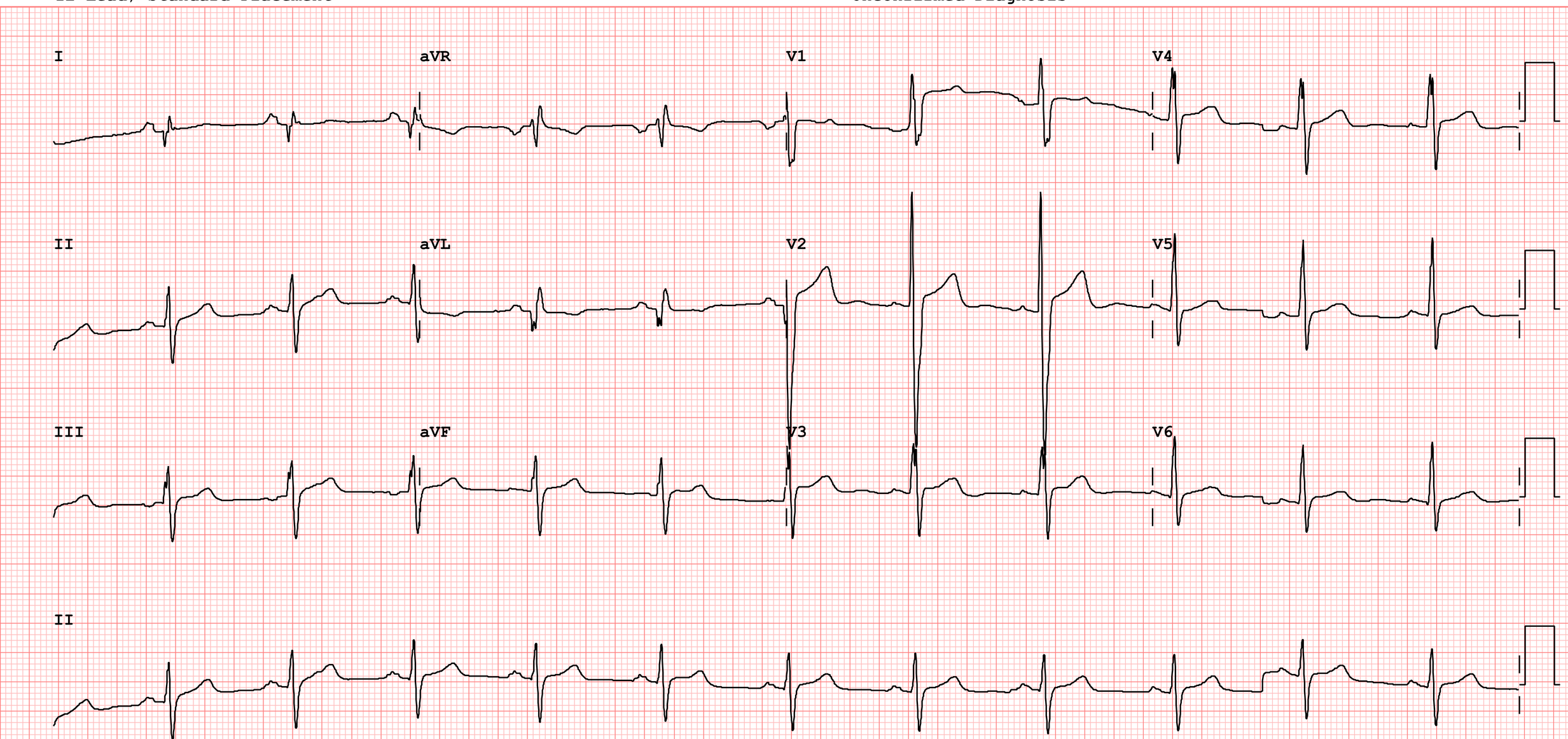
PULYALA ADHITHYA 25/09/2024 19:06:00

27 Years Male SRINIVASA HEART CENTRE,HNK,WGL.

Rate	70	. SINUS RHYTHM.....normal P axis, V-rate 50- 99
RR	857	. LAD, CONSIDER LEFT ANTERIOR FASCICULAR BLOCK.....axis(240,-40), S>R II III aVF
PR	156	. LATERAL INFARCT, OLD.....Q>40mS, flat T, V5 V6 I aVL
QRSD	107	. ST ELEVATION SUGGESTS ACUTE PERICARDITIS.....ST >0.10mV, ant/lat/inf
QT	397	
QTcB	429	
QTcF	418	
--AXIS--		
P	13	
QRS	-83	
T	78	

- ABNORMAL ECG -

12 Lead; Standard Placement Unconfirmed Diagnosis



Device: Speed: 25 mm/sec Limb: 10 mm/mV Chest: 10.0 mm/mV F 60~ 0.15-150 Hz 100B CL P?